Journal of Cardiothoracic Surgery BioMed Central



Open Access Letters to the Editor

Fixation artefact in an intra-operative frozen section: a potential cause of misinterpretation

Andrew M Thomson and William A Wallace*

Address: Division of Pathology, College of Medicine and Veterinary Medicine, The University of Edinburgh and Department of Pathology, Royal Infirmary of Edinburgh, Edinburgh

 $Email: Andrew\ M\ Thomson\ -\ Andrew\ Thomson\ @luht.scot.nhs.uk;\ William\ A\ Wallace\ ^*\ -\ William. Wallace\ @luht.scot.nhs.uk$

* Corresponding author

Published: 25 October 2007

Journal of Cardiothoracic Surgery 2007, 2:45 doi:10.1186/1749-8090-2-45

Received: 22 August 2007 Accepted: 25 October 2007

This article is available from: http://www.cardiothoracicsurgery.org/content/2/1/45

© 2007 Thomson and Wallace; licensee BioMed Central Ltd.

This is an Open Access article distributed under the terms of the Creative Commons Attribution License (http://creativecommons.org/licenses/by/2.0), which permits unrestricted use, distribution, and reproduction in any medium, provided the original work is properly cited.

Abstract

The intra-operative histological assessment of fresh tissue can provide valuable diagnostic information and guide surgical management, however, even a limited exposure to standard fixation agents can potentially compromise analysis. Defined handling strategies should exist to facilitate the receipt of all specimens, in their optimal state, by the laboratory.

Sir: The intra-operative histological assessment of fresh tissue can provide valuable diagnostic information and guide surgical management [1-4]. However, the production of stained sections from frozen tissue is a technically demanding procedure which is associated with a variety of artefacts that limit interpretation and restrict subsequent clinical impact [5]. As the following example illustrates, it is important that the tissue received by the laboratory is fresh and has not been inadvertently exposed to standard fixation agents prior to analysis.

We received a small biopsy, from an incidental lung lesion found in an 81-year-old male undergoing coronary artery bypass surgery, with a request to perform an intra-operative frozen-section. The tissue had been placed in a standard specimen container to facilitate transport; as a consequence, upon arrival, it had been exposed to formalin-buffered saline for approximately 5-10 minutes. Following consultation with the surgical team, and in light of the limited period of exposure to fixative, it was decided to proceed with analysis.

The initial histology (Figure 1A) suggested a range of possible diagnoses from: a mesenchymal lesion to adipose tissue associated with a cluster of atypical epithelial cells; in contrast, cryostat analysis of a second fresh biopsy, submitted without fixation, showed features typical of squamous carcinoma (Figure 1B). This diagnosis was confirmed by the formal paraffin sections from the original specimen in which, clusters of atypical cells containing large, pleomorphic nuclei, a prominent nucleolus and eosinophilic cytoplasm were readily identified (Figure 1C). Upon review of the original sections (Figure 1A), it was clear that artefactual 'ballooning' of the neoplastic cells had occurred probably as a consequence of partial fixation and subsequent freezing of the specimen.

This case illustrates that even transient tissue fixation can potentially compromise frozen-section analysis. Defined handling strategies should exist to facilitate the receipt of all specimens, in their optimal state, by the laboratory; when these protocols are not followed, extreme care should be taken in interpreting the histology.

Competing interests

The author(s) declare that they have no competing interests.

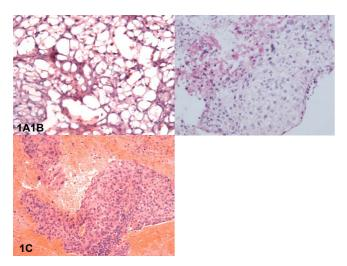

Figure I

(IA): Representative cryostat section of the first biopsy (exposed, prior to freezing, to 10% neutral buffered formalin) stained with haematoxylin and eosin (magnification ×400); (IB) Representative cryostat section of the second biopsy (which had not been exposed to fixative prior to freezing) stained with haematoxylin and eosin (magnification ×400); (IC) Formal paraffin section of the first biopsy stained with haematoxylin and eosin (magnification ×200).

Authors' contributions

All pertinent histological sections were viewed by both authors. The manuscript was drafted by AMT and reviewed and edited by WAW. Both authors read and approved the final manuscript.

References

- Shayan K, Langer JC, Smith C: Reliability of intraoperative frozen sections in the management of Hirschsprung's disease. J Pediatr Surg 2004, 39:1345-1348.
- Westra WH, Pritchett DD, Udelsman R: Intraoperative confirmation of parathyroid tissue during parathyroid exploration: a retrospective evaluation of the frozen section. Am J Surg Pathol 1998, 22:538-544.
- Reyes MG, Homsi MF, McDonald LW, Glick RP: Imprints, smears, and frozen sections of brain tumors. Neurosurgery 1991, 29:575-579.
- Sienk A, Allen TC, Zander DS, Cagle PT: Frozen section of lung specimens. Arch Pathol Lab Med 2005, 129:1602-1609.
- Desciak EB, Maloney ME: Artifacts in Frozen Section Preparation. Dermatol Surg 2000, 26:500-504.

Publish with **Bio Med Central** and every scientist can read your work free of charge

"BioMed Central will be the most significant development for disseminating the results of biomedical research in our lifetime."

Sir Paul Nurse, Cancer Research UK

Your research papers will be:

- available free of charge to the entire biomedical community
- peer reviewed and published immediately upon acceptance
- cited in PubMed and archived on PubMed Central
- ullet yours you keep the copyright

Submit your manuscript here: http://www.biomedcentral.com/info/publishing_adv.asp

