Journal of Cardiothoracic Surgery BioMed Central



Open Access Case report

Transvenous right ventricular pacing in a patient with tricuspid mechanical prosthesis

Juan Sierra¹ and José Rubio*²

Address: ¹Service of Cardiovascular Surgery, University hospital, Santiago de Compostela, Spain and ²Framan – Bugallido, 15866, La Coruña,

Email: Juan Sierra - jsierraq@terra.es; José Rubio* - framan1@hotmail.com

* Corresponding author

Published: 9 July 2008

Journal of Cardiothoracic Surgery 2008, 3:42 doi:10.1186/1749-8090-3-42

Received: 14 April 2008 Accepted: 9 July 2008

This article is available from: http://www.cardiothoracicsurgery.org/content/3/1/42

© 2008 Sierra and Rubio; licensee BioMed Central Ltd.

This is an Open Access article distributed under the terms of the Creative Commons Attribution License (http://creativecommons.org/licenses/by/2.0), which permits unrestricted use, distribution, and reproduction in any medium, provided the original work is properly cited.

Abstract

We report a patient in whom permanent endocardial pacing was accomplished by passage of the electrode through a mechanical tricuspid valve. Echocardiography study showed a minimal tricuspid regurgitation.

Case report

A 66 year-old woman was admitted to our hospital, because she had an episode of cardiovascular collapse requiring cardiopulmonary resucitation four days after cardiac operation in other hospital. The patient had previously undergone one closed and three open heart procedures. The first operation was a closed mitral surgery by a left thoracotomy. After nine years she needed new surgery because she had mitral stenosis and a mitral comisurotomy was done throught a sternotomy and under cardiopulmonary bypass. Ten years after the second operation, because she had mitral stenosis with extensive calcification of the anterior leaflet and aortic and tricuspid regurgitation, a double mitro-aortic valve replacement was done with two Bjork- Shiley (Shiley Inc - Irvine. CA, USA) prostheses. Also a De Vega tricuspid annuloplasty was performed. In 2002 symptoms of congestive heart failure, dyspnea and severe tricuspid insufficiency necessitated replacement of the tricuspid valve by a Carbo Medics Prosthesis (CarboMedics Inc, Austin, Tex - USA). This operation was performed through right thoracotomy. The patient was discharged from the hospital one week later.

Four days later, she was admitted to our hospital because she had an episode of cardiovascular collapse requiring cardiopulmonary resucitation. The physical examination was remarkable for elevated jugular venous pressure.

Chest radiography revealed the presence of important bilateral pleural effusion and a right ventricle enlargement. The ECG showed atrial fibrillation with a ventricular rate of 35 beats/min. No Digoxin or Beta Blocker treatment was present.

Transthoracic echocardiography demostrated a normal function of the three prosthesis and a decreased right ventricular function.

The patient who was on an anticoagulant therapy with coumadin, was put on a regimen of heparin. After three days and to avoid a new thoracotomy(Fifth) a left ventricular pacing with an endocardial lead through the coronary sinus was performed. The stimulation threshold there was 4 V at 0,5 ms and the R wave amplitude was 10 mV. New positions were tried and due to the high stimulation threshold, we decided to place the lead in the right ventricle through the tricuspid prosthesis (fig 1). The stimulation Threshold was 0,6 V at 0,5 ms. The R wave amplitude was 16 mV, the impedance was 700 om. The electrocardiogram showed normal ventricular pacing, the

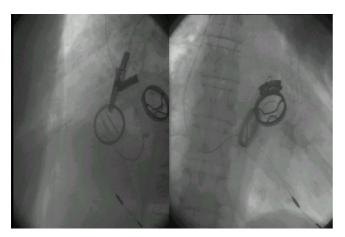

Figure 1Two different projections with the lead through the tricuspid prosthesis. Only one leaflet is affected.

lead was connected to a single chamber rate adaptative pacemaker (Kairos SR. Biotronik) which was placed in a subfascial prepectoral pocket. After a week an x-ray revealed that the lead position remained stable.

Transesophageal echocardiography showed a mild tricuspid regurgitation with a pulmonary artery pressure of 60 mmHg and a right ventricle with a better function than before the implantation.

Discussion

In this article we reported the first case, to our knowledge, of a transvenous right ventricular pacing in a patient with tricuspid mechanical prosthesis and multiple previous heart surgeries. Patients undergoing tricuspid valve replacement frequently require permanent pacing and if a permanent pacemaker was not implanted at the time of valve replacement, a new thoracotomy would be necessary for epicardial lead implantation. A transvenous lead implantation with Ventricular pacing from the coronary sinus is a feasible approach in patients with tricuspid mechanical prosthesis [1], but as was described by Lee [2] acute stimulation thresholds are higher and this was the case with our patient.

The endoscopic surgery is another possibility, but patients with obvious dense adhesions not be scheduled for an endoscopic procedure [3] because a failure during surgery requires obligatory conversion to an open procedure and may be exceptionally dangerous in patients with multiple previous cardiothoracic surgeries.

Pernenkil [4] described a permanent endocardial pacing through a porcine bioprosthetic tricuspid valve without problems in a long term follow-up, but as was described by Winter [1], transvenous right ventricular endocardial

pacing is contraindicated in patients with tricuspid mechanical prosthesis and this was true with the use of old generation prostheses (monodisc).

With bileaflet prosthesis it is possible to pace the right ventricle without important hemodynamics alterations. Since only one leaflet is affected, as in our case, the tricuspid regurgitation is minimal.

Authors' contributions

JS and JR were the surgeons. All authors read and approved the final manuscript.

Consent

Written informed consent was obtained from the patient for publication of this case Report and accompanying images.

References

- Winter J, Gramsch-Zabel H, Furst G, Koch JA, Zimmermann N, Gams E: Long-term follow-up ventricular pacing via a posterior cardiac vein after mechanical tricuspid valve replacement. PACE 2001. 24:125-126.
- Lee ME: Special considerations in ventricular pacing in patients with tricuspid valve disease. Ann Thorac Surg 1983, 36(1):89-92.
- Walker WS: Complications and pitfalls in video-assisted thoracic surgery. In Minimal access cardiothoracic surgery 1st edition. Edited by: Yim A, Hazerlrigg S, Izzat M, Landreneau R, Mack M, Naunheim K. Philadelphia: W. B. Saunders Company; 2000:341-48.
- 4. Pernenkil R, Wright JS: Endocardial pacing through a prosthetic tricuspid valve. PACE 1990, 13:1365-1366.

Publish with **Bio Med Central** and every scientist can read your work free of charge

"BioMed Central will be the most significant development for disseminating the results of biomedical research in our lifetime."

Sir Paul Nurse, Cancer Research UK

Your research papers will be:

- available free of charge to the entire biomedical community
- peer reviewed and published immediately upon acceptance
- cited in PubMed and archived on PubMed Central
- yours you keep the copyright

Submit your manuscript here: http://www.biomedcentral.com/info/publishing_adv.asp

